Ovine footrot: new insights into bacterial colonisation

Journal:	Veterinary Record
Manuscript ID	vetrec-2015-103610.R2
Article Type:	Paper
Date Submitted by the Author:	n/a
Complete List of Authors:	Maboni, Grazieli; University of Nottingham, School of Veterinary Medicine and Science Frosth, Sara; University of Agricultural Sciences, Department of Biomedical Sciences and Veterinary Public Health Aspán, Anna; National Veterinary Institute, Department of Microbiology Totemeyer, Sabine; University of Nottingham, School of Veterinary Medicine and Science
Abstract:	Ovine footrot is characterised by interdigital dermatitis (ID) and by the separation of the skin and hoof horn (underrunning footrot). Dichelobacter nodosus is the essential pathogen causing footrot; the role of other microorganisms in this disease remains unclear. The aims of this study were: (i) to investigate the colonisation of D. nodosus, Fusobacterium necrophorum and Treponema spp. in biopsies from the ovine interdigital skin of healthy, ID and footrot affected feet and (ii) to characterize the virulence of D. nodosus strains in those biopsies. Post-slaughter biopsy samples (n=241) were collected and analysed by real-time PCR to determine prevalence and load of the different bacterial species. The highest prevalence and load of D. nodosus were found on feet with ID. The vast majority of samples contained virulent D. nodosus and some samples contained both virulent and benign D. nodosus. Notably, the more pathogenic subspecies of F. necrophorum was found in samples from UK sheep. Our findings provide further insights into the role bacterial colonisation may play in the early stage of ID and in the progression towards footrot.

SCHOLARONE[™] Manuscripts 3/2

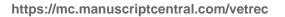

2		
3		
4	1	Ovine footrot: new insights into bacterial colonisation
5		
6	2	
7	_	
8	3	G. Maboni ^a BVetMed, MSc; S. Frosth^{b,c} MSc; A. Aspán^c MSc, PhD;
9	5	G. Mabolii Dvetmeu, Mot, S. Flostii Mot, A. Aspail Mot, Fild,
10	4	S. Tötemeyer ^{a,d} DiplBiol, PhD
11 12		
12	5	
14	6	^a University of Nottingham, School of Veterinary Medicine and Science,
15	0	onversity of tottingham, benoor of veterinary realence and belence,
16	7	Sutton Bonington, United Kingdom
17	~	
18	8	
19	9	^b Department of Biomedical Sciences and Veterinary Public Health, Swedish
20	2	
21	10	University of Agricultural Sciences, Uppsala, Sweden
22	11	
23 24	11	
25	12	^c Department of Microbiology, National Veterinary Institute (SVA), Uppsala,
26	10	Gweden
27	13	Sweden
28	14	
29		
30	15	^d Email for correspondence: sabine.totemeyer@nottingham.ac.uk
31	16	
32 33		
34	17	
35	1,	
36	18	
37	10	
38	19	
39	19	
40	20	
41 42	20	
43	24	
44	21	
45		
46	22	
47		
48	23	
49		
50 51	24	
52		
53	25	
54		
55	26	
56	-	
57	27	
58 50		
59 60		
00		1

29 ABSTRACT

Ovine footrot is characterised by interdigital dermatitis (ID) and by the separation of the skin and hoof horn (underrunning footrot). Dichelobacter nodosus is the essential pathogen causing footrot; the role of other microorganisms in this disease remains unclear. The aims of this investigate the colonisation of D. study were: (i) to nodosus, Fusobacterium necrophorum and Treponema spp. in biopsies from the ovine interdigital skin of healthy, ID and footrot affected feet and (ii) to characterize the virulence of *D. nodosus* strains in those biopsies. Post-slaughter biopsy samples (n=241) were collected and analysed by real-time PCR to determine prevalence and load of the different bacterial species. The highest prevalence and load of *D. nodosus* were found on feet with ID. The vast majority of samples contained virulent D. nodosus and some samples contained both virulent and benign *D. nodosus*. Notably, the more pathogenic subspecies of F. necrophorum was found in samples from UK sheep. Our findings provide further insights into the role bacterial colonisation may play in the early stage of ID and in the progression towards footrot.

INTRODUCTION

Ovine footrot is a major cause of lameness affecting sheep welfare worldwide (Goddard and others 2006), it is characterized by two different clinical presentations, interdigital dermatitis (ID) and underrunning footrot. ID is an initial inflammation of the interdigital skin where the superficial epidermal layers are inflamed, damaged and slough off irregularly and it may develop into underrunning footrot, which is characterized by the separation of the hoof horn from the sensitive underlying tissue (Beveridge 1941, Egerton and others 1969). In Australia, mild/benign footrot is also used synonymously for ID and underrunning footrot is called virulent footrot (Raadsma and Dhungyel 2013).

Footrot is a complex disease with Dichelobacter nodosus, a Gram negative anaerobic bacterium, as the essential pathogen causing underrunning footrot (Egerton and others 1969, Kennan and others 2001, Han and others 2008, Kennan and others 2010). D. nodosus load was found to be already increased in ID prior to the development of underrunning footrot, therefore suggesting that *D. nodosus* load drives the early stages of infection (Witcomb and others 2014, Witcomb and others 2015). Additionally, the occurrence of this disease is associated with different factors such as the virulence of D. nodosus strains (Kennan and others 2010), farm management (Green and others 2007), environmental conditions (Wassink and others 2005, Muzafar and others 2016) and initial damage in the epithelium of the interdigital skin (Beveridge 1941, Egerton and others 1969).

2
3
4
5
5
6
7
Q
o o
9
10
11
12
13
9 10 11 12 13 14 15
14
15
16
16 17
18
19
10
20
21
22
23
20 21 22 23 24
24 05
25
26
27
28
20
29
30
31
32
25 26 27 28 29 30 31 32 33 34 35
24
34
35
36
36 37 38 39
30
30
39
40
41
42
43
44
45
46
47
48
49
50
51
52
53
53 54
55
56
57
58
59
60

1 2

> 72 Whole genome sequencing demonstrated that D. nodosus has a global conserved bimodal population, correlating with virulent and benign 73 phenotypes (Kennan and others 2014). A large number of virulent 74 75 D. nodosus strains were identified in Australia (Kennan and others 2014), while in Scandinavian countries, such as Sweden, mainly benign strains 76 have been found (Frosth and others 2015). In UK flocks, virulent 77 D. nodosus was more prevalent than benign in swabs from sheep with ID 78 and footrot (Moore and others 2005). Virulent and benign D. nodosus 79 strains differ in their ability to degrade the extracellular matrix of the host 80 due to enzymatic activity of extracellular proteases (Riffkin and others 81 1995). The acidic protease AprV2 is responsible for the overall elastase 82 activity of virulent strains and was shown to be essential for the 83 development of footrot, while the acidic protease AprB2 is associated with 84 a benign phenotype (Kennan and others 2010). Importantly, presence of 85 virulent D. nodosus strains does not always correlate with severity of 86 clinical presentations since virulent D. nodosus has also been identified in 87 sheep without any clinical sign and in ID cases (Stäuble and others 2014, 88 Moore and others 2005). 89

> In addition, *Fusobacterium necrophorum*, *Treponema* spp. and a range of other bacterial genera have been identified in the ovine interdigital skin (Roberts and Egerton 1969, Bennett and others 2009, Calvo-Bado and others 2011, Frosth and others 2015). The role of *F. necrophorum* in this disease still needs to be fully understood, with two hypothesis currently discussed: (1) *F. necrophorum* is important to

Veterinary Record

96 establish ID prior to *D. nodosus* infection and hence initiates the disease 97 (Egerton and others 1969), or (2) *F. necrophorum* is involved in the 98 persistence and severity of footrot, once the underrunning lesion has 99 developed, playing a role as an opportunistic, secondary pathogen 100 (Witcomb and others 2014, Witcomb and others 2015). *F. necrophorum* is 101 divided into subspecies *necrophorum* and *funduliforme*, the first is 102 described to be more pathogenic (Tan and others 1996).

Treponema spp. are usually free living spirochetes, but they have been associated with contagious ovine digital dermatitis (CODD) (Sullivan and others 2015) and bovine digital dermatitis (BDD) (Gomez and others 2012). BDD and CODD have polytreponemal aetiology with different Treponema species involved in their pathogenesis (Savers and others 2009, Sullivan and others 2015). Initial identification of spirochetes in ovine footrot lesions was reported by Beveridge (1941. Recent studies identified Treponema spp. in a sheep with ID lesions from a flock with footrot history (Calvo-Bado and others 2011) and were found in both flocks and feet, with and without footrot (Frosth and others 2015). Hence it suggests that further investigation to elucidate their role and whether different species of Treponema can be identified in ovine footrot is warranted.

Taken together, current data suggest that footrot is a polymicrobial disease and *D. nodosus* and other microorganisms might have a synergistic relationship. However, the role of bacterial diversity and load and how that differ between healthy, ID and footrot feet remains unclear. In this

context, the aims of this study were (i) to investigate the colonisation of *D. nodosus, F. necrophorum, Treponema* spp. and eubacteria, and (ii) to characterize the virulence of *D. nodosus* strains in a cross section of healthy, ID and footrot abattoir biopsies from the ovine interdigital skin.

125 MATERIAL AND METHODS

Collection of tissue biopsies

This study included 241 ovine interdigital post-slaughter biopsies collected at an abattoir using a convenience sampling approach due to variable availability of the clinical conditions at slaughter. The entire sample set included 79 healthy, 39 mild interdigital dermatitis (slight lesion with $\leq 5\%$ of the interdigital skin space affected), 26 moderate/severe interdigital dermatitis (interdigital skin lesions with $\geq 5\%$ of the interdigital space affected), and 97 footrot samples (Table 1). Of these, 40 animals had all four feet sampled, total of 160 samples. During two visits to the abattoir (01/11/2013 and 04/11/2013) it was not possible to follow the same animal on the processing line, therefore 78 feet biopsies were collected without the information if they belonged to the same sheep (Table 1). Since the animals were sampled in the processing line of the abattoir, no information regarding sheep breed or other characteristics were available for this study.

At the abattoir, all feet disease status was scored by two different scorers with one of the scorers present during all visits in order to standardise the sampling and scoring method, for details see Table 1. The

Page 7 of 27

Veterinary Record

scoring system was adapted from Parsonson and others (1967), allowing classification into healthy, ID or footrot feet according to established scoring criteria: absence of interdigital skin lesion = healthy; slight interdigital skin lesion (\leq 5% affected) = mild ID; moderate to severe ID lesion (>5% affected); presence of underrunning lesion = footrot.

Tissues were collected as described previously (Davenport and others 2014) and placed into RNALater[®] (Sigma-Aldrich, Saint Louis, USA) at 4°C prior to long term storage at -20°C.

153 DNA extraction and real-time PCR assays

For enzymatic digestion, each tissue was cut into small pieces and incubated with 180µl of ATL buffer and 20µl of proteinase K (20mg/ml) (QIAGEN, Hilden, Germany) at 56°C for 3 hours. DNA was isolated using the OIAamp cador[®] kit according to manufacturer's recommendations and eluted in 50µl AVE buffer (QIAGEN, Hilden, Germany). The final DNA concentration was determined using NanoDrop[®] (ND-1000, (Thermo Fisher Scientific Inc., Waltham, USA). Bacterial load was quantified using real-time PCR based on 16S rRNA gene for eubacteria (Strub and others 2007) and *D. nodosus* (Frosth and others 2012) and the intergenic spacer region 2 (ISR2) containing a tRNAIle gene for *Treponema* spp. (Frosth and others 2015). Real-time PCR for F. n. subsp. necrophorum and F. n. subsp. *funduliforme* targeted the *gyrB* gene (Frosth and others 2015). Differentiation between virulent and benign D. nodosus was performed based on the presence of aprV2 (virulent) and aprB2 (benign) genes

(Frosth and others 2015). D. nodosus and eubacteria assays were performed using PCR Lightcycler[®] 480 (Roche Applied Science, Penzberg, Germany). Virulent and benign D. nodosus, F. necrophorum and Treponema spp. assays were carried out in an Applied Biosystems[®] 7500 Fast Real-Time PCR System (Thermo Fisher Scientific Inc., Waltham, USA).

Statistical analysis

Fisher's exact test was performed for bacterial prevalence and Oneway ANOVA followed by Dunn's multiple comparisons test for bacterial load using GraphPad Prism[®] (Version 6.0, La Jolla, USA). Confidence intervals of were calculated using prevalence data Graphpad Software (http://graphpad.com/guickcalcs/confInterval2/). A P-value ≤ 0.05 was considered significant.

Prevalence and load of D. nodosus, F. necrophorum and Treponema spp. in tissues from the ovine interdigital skin

The prevalence of *D. nodosus*, *F. necrophorum*, *Treponema* spp. and eubacteria was investigated in the ovine interdigital skin biopsies. All samples were positive for eubacteria (100% of prevalence). Both total D. nodosus and virulent D. nodosus were significantly more prevalent in mild ID (P<0.05 and P<0.01, respectively), moderate/severe ID (P<0.001 and P<0.0001, respectively) and footrot (P<0.05 and P<0.01,

Page 9 of 27

Veterinary Record

respectively) in comparison with healthy feet, with highest prevalence in moderate/severe ID samples. Moreover, total D. nodosus and virulent D. nodosus were significantly more prevalent in moderate to severe ID than in footrot samples (Fig 1a, see online supplementary appendix 1). In contrast, benign D. nodosus was only detected in 7% (17/241) of the samples (Fig 1b). Mixed populations of benign and virulent D. nodosus strains were found in a small number of samples across all clinical conditions (Fig 1b).

F. necrophorum was detected in 15% (36/241) of the samples, with 14.5% (35/241) positive for F. necrophorum subsp. necrophorum, only two samples positive for *F. necrophorum* subsp. *funduliforme* and one sample positive for both subspecies. F. necrophorum was significantly more prevalent in footrot than in healthy feet (P<0.05) (Fig 1c). Presence of both D. nodosus and F. necrophorum in the same tissue sample or virulent D. nodosus and F. necrophorum in the same tissue was significantly higher in footrot compared to healthy feet (P<0.01 and P<0.01, respectively). Treponema spp. prevalence was very low (8%, 20/241) and similar across all clinical conditions (Fig 1d) (see online supplementary appendix 1).

Similar proportion of eubacterial DNA was detected at around $0.06\%\pm0.020$ (mean \pm standard error of the mean) of total DNA for all samples, with $0.07\%\pm0.041$ for healthy samples, $0.028\%\pm0.007$ mild ID, 0.027 ± 0.011 for moderate/severe ID and 0.073 ± 0.039 for footrot samples. *D. nodosus* load was significantly higher in moderate/severe ID and footrot in comparison to healthy feet (P<0.0001 for both) (Fig 2a).

Virulent *D. nodosus* load was significantly increased in mild ID, moderate/severe ID and footrot compared with a healthy feet (P=0.001, P<0.0001 and P<0.0001, respectively), with highest load in moderate/severe ID (Fig 2b). F. necrophorum load was significantly increased in footrot but not in ID samples (P=0.022) (Fig 2c). The highest Treponema spp. load was found in footrot followed by healthy feet (Fig 2d).

In summary, while eubacterial load were similar in all feet, both prevalence and load of total and virulent *D. nodosus* were highest in moderate to severe ID, while *F. necrophorum* were highest in footrot samples.

DISCUSSION

In this study we provided further insights into the bacterial colonisation present in healthy, ID and footrot ovine feet. We found similar patterns regarding the prevalence and load of *D. nodosus* and *F. necrophorum* in post slaughter biopsies from the interdigital space as previous studies in UK sheep flocks using swabs and biopsies (Moore and others 2005, Calvo-Bado and others 2011, Witcomb and others 2014, Witcomb and others 2015).

As expected, the highest *D. nodosus* prevalence and load found in this study was in ID samples, hence supporting the hypothesis that *D. nodosus* drives the development of the early stages of footrot (Witcomb and others 2014, Witcomb and others 2015). Interestingly, *D. nodosus* was

Veterinary Record

found in a large proportion of biopsy samples from healthy feet (58%, 46/79), suggesting it might be present in the stratum corneum (horny layer) but not necessarily causing disease. It is also possible that these visibly healthy feet might have had subclinical footrot and may have developed underrunning lesions in the following days. Risk factors for the development of underrunning footrot in addition to the presence of virulent D. nodosus include poor foot conformation (Kaler and others 2010), superficial skin damage (Egerton and others 1969), sheep breed (Emery and others 1984) and presence of co-infecting bacteria such as *F. necrophorum* (Egerton and others 1969, Roberts and Egerton 1969).

In this study, the majority of *D. nodosus* present in the ovine interdigital skin biopsies were virulent strains. Similarly, high prevalence of virulent *D. nodosus* in the UK sheep was identified previously using gelatinase gel protease assay (Moore and others 2005). Therefore, these studies demonstrate that virulent strains are currently circulating in UK flocks. In contrast, in Sweden where underrunning footrot is not endemic, most of the *D. nodosus* were found to be benign (Frosth and others 2015). We found a mixed population of benign and virulent *D. nodosus* strains in the same feet, a potential synergistic role of benign and virulent strains needs still to be investigated.

F. necrophorum prevalence and load were higher in footrot than in ID and healthy samples. These results, together with other published data that also found an increased presence of *F. necrophorum* in footrot lesions (Beveridge 1941, Bennett and others 2009, Witcomb and others 2014,

Witcomb and others 2015), support the hypothesis that *F. necrophorum* contributes to the pathogenesis of underrunning footrot. *F. necrophorum* was presumed to facilitate *D. nodosus* invasion (Egerton and others 1969), in the present study we found that the presence of both *D. nodosus* and *F. necrophorum* in the same tissue was significantly higher in footrot than in healthy feet; nevertheless, the exact nature and the role of the synergy between *F. necrophorum* and *D. nodosus* remains unclear.

Only a small number (9%, 7/79) of healthy biopsy samples were positive for *F. necrophorum* in this study. Similarly, Witcomb and others (2015) found low prevalence of F. necrophorum in swabs (8%, 1/12) and biopsies (8%, 1/12) from healthy feet, but in an earlier study where swabs were repeatedly collected from 18 sheep during 5 weeks, F. necrophorum was found in 62% (140/225) of healthy feet (Witcomb and others 2014). This suggests that the prevalence of *F. necrophorum* in healthy feet varies according to sampling structure and collection methods. F. necrophorum is a commensal in the alimentary tract (Smith and Thornton 1997) and might be present in faeces contaminating ovine feet. Moreover, it was also detected on swabs taken from the oral cavity of sheep and suggested it might be transmitted from the mouth of sheep to the paddock (Bennet and others 2009); hence, the significance of *F. necrophorum* in healthy ovine interdigital skin remains unclear, it may colonise healthy skin as a commensal microorganism without causing any skin disease, while in damaged skin, F. necrophorum colonisation may initiate ID and, thus, predispose the invasion of *D. nodosus*. Whether *D. nodosus* essentially

287 requires *F. necrophorum* colonisation to facilitate its skin invasion remains288 unclear.

F. necrophorum is divided into subspecies necrophorum and *funduliforme*, the first is described to be more pathogenic due to a higher lipopolysaccharide content and higher production of leukotoxin (Tan and others 1996). In this study, the majority of positive samples for F. necrophorum was subsp. necrophorum. Previous studies investigating this bacterium in UK flocks did not differentiate the subspecies of F. necrophorum (Witcomb and others 2014, Witcomb and others 2015). Therefore, despite the fact that this sample set is small, this is the first study suggesting that F. necrophorum subsp. necrophorum may be the more prevalent subspecies circulating in UK flocks. Since F. n. subsp. *necrophorum* is described to be more virulent than *F. n.* subsp. funduliforme (Tan and others 1996) and considering the fact that this bacterium may exacerbate footrot lesions, there might be an association between the high prevalence of severe footrot lesions in the UK and the presence of F. n. subsp. necrophorum. In contrast, in Swedish flocks where most of the footrot lesions were associated with mild footrot, F. n. subsp. funduliforme was more prevalent than F. n. subsp. necrophorum (Frosth and others 2015).

307 Spirochaetes have also been identified in ID and/or footrot lesions 308 (Beveridge 1941, Calvo-Bado and others 2011, Frosth and others 2015). 309 In the present study, a small number of biopsies were positive for *Treponema* spp. with similar prevalence in healthy, ID and footrot feet.

Similarly, low detection of Treponema spp. in ovine biopsies from UK sheep was also reported by Calvo-Bado and others (2011); moreover, no significant association between Treponema spp. and footrot was reported by Frosth and others (2015). Hence, whether the low detection of Treponema spp. reflects its importance in the footrot pathogenesis remains an open question to be further elucidated. We amplified treponemal DNA using a genus-specific qPCR and not a species-specific assay, hence detecting free living as well as pathogenic *Treponema* spp.; therefore more studies are warranted to characterize the *Treponema* species commonly present in ovine footrot. In contrast to early investigations reporting that an initial infection with *D. nodosus* is often followed by an infection with Treponema spp. (Beveridge 1941, Thomas 1962), we only found 3% of the biopsies (8/241) positive for both virulent *D. nodosus* and *Treponema* spp. A limitation of using abattoir samples is that it is impossible to

investigate the progression of the disease and thus verify whether healthy or ID feet positive for *D. nodosus* would develop footrot lesions. On the other hand, an advantage of using abattoir samples is the ability to collect biopsies from animals that are slaughtered for other purposes than this study and detect bacteria localized within tissues.

Conclusions

The results presented in this study, together with other published data confirm that D. nodosus is mainly associated with ID stage, and

Veterinary Record

F. necrophorum with footrot stage; therefore supporting that *D. nodosus* drives the early stages of footrot and F. necrophorum plays a role in the pathogenesis of ovine footrot. Moreover, virulent *D. nodosus* population is more prevalent than benign in UK flocks. Treponema spp. was detected in few samples; hence further studies are warranted to provide more detailed information about the role *Treponema* spp. may have in ovine footrot. Additionally, this study reports novel results regarding the higher prevalence of *F. necrophorum* subsp. *necrophorum* than subsp. funduliforme in sheep from the UK, and a mixed population of virulent and benign *D. nodosus* present in the same skin biopsy.

345 Conflicts of interest

346 Authors declare that they have no conflicts of interest.

348 Acknowledgements

This work was funded by the University of Nottingham and Swedish Farmers' Foundation for Agricultural Research is also acknowledged for financial support. GM had a fellowship from the Coordination for the Improvement of Higher Education (CAPES, Brazil). We thank Marianne Gilhuus for kindly providing DNA from *D. nodosus*.

References

BENNETT, G., HICKFORD, J., ZHOU, H., LAPORTE, J. & GIBBS, J. (2009) Detection of Fusobacterium necrophorum and Dichelobacter nodosus in lame cattle on dairy farms in New Zealand. Research in Veterinary Science 87, 413-415 BEVERIDGE, W. I. B. (1941) Foot-rot in sheep: a transmissible disease due to infection with Fusiformis nodosus (n. sp.): studies on its cause, epidemiology and control. CSIRO Australian Bulletin 140, 1-56 CALVO-BADO, L. A., OAKLEY, B. B., DOWD, S. E., GREEN, L. E., MEDLEY, G. F., UL-HASSAN, A., BATEMAN, V., GAZE, W., WITCOMB, L., GROGONO-THOMAS, R., KALER, J., RUSSELL, C. L. & WELLINGTON, E. M. H. (2011) Ovine pedomics: the first study of the ovine foot 16S rRNA-based microbiome. The ISME Journal 5, 1426-1437 DAVENPORT, R., HEAWOOD, C., SESSFORD, K., BAKER, M., BAIKER, K., BLACKLAWS, B., KALER, J., GREEN, L. & TÖTEMEYER, S. (2014) Differential expression of Toll-like receptors and inflammatory cytokines in ovine interdigital dermatitis and footrot. Veterinary Immunology and Immunopathology 161, 90-8 EGERTON, J. R., ROBERTS, D. S. & PARSONSON, I. M. (1969) The aetiology and pathogenesis of ovine foot-rot. A histological study of the bacterial invasion. Journal of Comparative Pathology 79, 207-217

Veterinary Record

1		
2 3 4	381	
5 6	382	EMERY, D.L., STEWART, D.J. & CLARK, B.L. (1984) The comparative
7 8	383	susceptibility of five breeds of sheep to foot-rot. Australian Veterinary
9 10 11	384	Journal 61 , 85-88
12 13	385	
14 15	386	FROSTH, S., KÖNIG, U., NYMAN, A.K., PRINGLE, M. & ASPÁN, A. (2015)
16 17 18	387	Characterisation of Dichelobacter nodosus and detection of Fusobacterium
19 20	388	necrophorum and Treponema spp. in sheep with different clinical
21 22 22	389	manifestations of footrot. Veterinary Microbiology 179, 82-90
23 24 25	390	
26 27	391	FROSTH, S., SLETTEMEÅS, J. S., JØRGENSEN, H. J., ANGEN, Ø. & ASPÁN,
28 29 30	392	A. (2012) Development and comparison of a real-time PCR assay for
31 32	393	detection of Dichelobacter nodosus with culturing and conventional PCR:
33 34	394	harmonisation between three laboratories. Acta Veterinaria Scandinavica
35 36 37	395	54 , 6
38 39	396	
40 41	397	GODDARD, P., WATERHOUSE, T., DWYER, C. & STOTT, A. (2006) The
42 43 44	398	perception of the welfare of sheep in extensive systems. Small Ruminant
45 46	399	Research 62 , 215-225
47 48	400	
49 50 51	401	GOMEZ, A., COOK, N.B., BERNARDONI, N.D., RIEMAN, J., DUSICK, A.F.,
52 53	402	HARTSHORN, R., SOCHA, M.T., READ, D.H. & DÖPFER, D. (2012) An
54 55	403	experimental infection model to induce digital dermatitis infection in
56 57 58	404	cattle. Journal of Dairy Science 95 1821–1830
59		

40	5
40	5 GREEN, L. E., WASSINK, G. J., GROGONO-THOMAS, R., MOORE, L. J. &
40	MEDLEY, G. F. (2007) Looking after the individual to reduce disease in the
40	B flock: a binomial mixed effects model investigating the impact of
40	individual sheep management of footrot and interdigital dermatitis in a
41	prospective longitudinal study on one farm. Preventive Veterinary
41	Medicine 78 , 172-178
41	2
41	HAN, X., KENNAN, R. M., DAVIES, J. K., REDDACLIFF, L. A., DHUNGYEL, O.
41	P., WHITTINGTON, R. J., TURNBULL, L., WHITCHURCH, C. B. & ROOD, J.
41	I. (2008) Twitching motility is essential for virulence in <i>Dichelobacter</i>
41	nodosus. Journal of Bacteriology 190 , 3323-3335
41	
41	KALER, J., MEDLEY, G. F., GROGONO-THOMAS, R., WELLINGTON, E. M.,
41	O CALVO-BADO, L. A., WASSINK, G. J., KING, E. M., MOORE, L. J.,
42	RUSSELL, C. & GREEN, L. E. (2010) Factors associated with changes of
42	state of foot conformation and lameness in a flock of sheep. <i>Preventive</i>
42	2 Veterinary Medicine 97 , 237-244
42	3
42	KENNAN, R. M., DHUNGYEL, O. P., WHITTINGTON, R. J., EGERTON, J. R. &
42	5 ROOD, J. I. (2001) The type IV fimbrial subunit gene (fimA) of
42	5 Dichelobacter nodosus is essential for virulence, protease secretion, and
42	natural competence. Journal of Bacteriology 183, 4451-4458
42	3

Veterinary Record

429	KENNAN, R. M., GILHUUS, M., FROSTH, S., SEEMANN, T., DHUNGYEL, O.
430	P., WHITTINGTON, R. J., BOYCE, J. D., POWELL, D. R., ASPÁN, A.,
431	JØRGENSEN, H. J., BULACH, D. M. & ROOD, J. I. (2014) Genomic
432	evidence for a globally distributed, bimodal population in the ovine footrot
433	pathogen Dichelobacter nodosus. MBio 5, e01821-14
434	
435	KENNAN, R. M., WONG, W., DHUNGYEL, O. P., HAN, X., WONG, D.,
436	PARKER, D. and others (2010) The subtilisin-like protease AprV2 is
437	required for virulence and uses a novel disulphide-tethered exosite to bind
438	substrates. PLoS Pathogens 6, e1001210
439	
440	MOORE, L. J., WASSINK, G. J., GREEN, L. E. & GROGONO-THOMAS, R.
441	(2005) The detection and characterisation of Dichelobacter nodosus from
442	cases of ovine footrot in England and Wales. Veterinary Microbiology 108,
443	57-67
444	
445	MUZAFAR, M., GREEN, L. E., CALVO-BADO, L. A., TICHAUER, E., KING, H.,
446	JAMES, P. & WELLINGTON, E. M. (2016) Survival of the ovine footrot
447	pathogen <i>Dichelobacter nodosus</i> in different soils. <i>Anaerobe</i> 38 , 81-87
448	
449	PARSONSON, I. M., EGERTON, J. R. & ROBERTS, D. S. (1967) Ovine
450	interdigital dermatitis. Journal of Comparative Pathology 77, 309-313
451	

60

3 4	452	RAADSMA, H.W. & DHUNGYEL, O.P. (2013) A review of footrot in sheep:
5 6	453	new approaches for control of virulent footrot. Livestock Science 156,
7 8	454	115-125
9 10 11	455	
12 13	456	RIFFKIN, M. C., WANG, L.F., KORTT, A.A. & STEWART, D.J. (1995) A single
14 15	457	amino-acid change between the antigenically different extracellular serine
16 17 18	458	proteases V2 and B2 from Dichelobacter nodosus. Gene 167, 279–283
19 20	459	
21 22 23	460	ROBERTS, D. S. & EGERTON. J. R. (1969) The aetiology and pathogenesis
23 24 25	461	of ovine foot-rot. The pathogenic association of Fusiformis nodosus and F.
26 27	462	necrophorus. Journal of Comparative Pathology 79, 217-227
28 29 20	463	
30 31 32	464	SAYERS, G., MARQUES, P. X., EVANS, N. J., O'GRADY, L., DOHERTY, M. L.,
33 34	465	CARTER, S. D. & NALLY, J. E. (2009) Identification of spirochetes
35 36 27	466	associated with contagious ovine digital dermatitis. Journal of Clinical
37 38 39	467	Microbiology 47 , 1199-1201
40 41	468	
42 43 44	469	SMITH, G. R. & THORNTON, E. A. (1997) Classification of human and
44 45 46	470	animal strains of Fusobacterium necrophorum by their pathogenic effects
47 48	471	in mice. Journal of Medical Microbiology 46 , 879-882
49 50 51	472	
52 53	473	STÄUBLE, A., STEINER, A., NORMAND, L., KUHNERT, P. & FREY, J. (2014)
54 55 56 57 58 59	474	Molecular genetic analysis of <i>Dichelobacter nodosus</i> proteases AprV2/B2,

Veterinary Record

2	
2	
3	
4	
5	
3 4 5 6	
1	
8	
à	
10	
8 9 10 11 12 13 14 15 16 17 18 19	
11	
12	
13	
14	
15	
16	
17	
18	
10	
20	
20	
21	
22	
23	
24	
25	
26	
24 25 26 27 28	
21	
28	
29 30 31 32 33 34 35 36 37	
30	
31	
32	
33	
34	
25	
30	
36	
37	
38	
39	
40	
41	
42	
43	
43 44	
45	
46	
47	
48	
49	
50	
51	
52	
52	
53	
54	
55	
56	
57	
58	
59	

475 AprV5/B5 and BprV/B in clinical material from European sheep flocks.
476 *Veterinary Microbiology* **168**, 177-184

477

STRUB, S., VAN DER PLOEG, J., NUSS, K., WYSS, C., LUGINBUHL, A., &
STEINER, A. (2007) Quantitation of *Guggenheimella bovis* and
treponemes in bovine tissues related to digital dermatitis. *FEMS Microbiology Letters* 269, 48–53

482

SULLIVAN, L.E., CLEGG, S.R., ANGELL, J.W., NEWBROOK, K., BLOWEY, 483 R.W., CARTER, S.D., BELL, J., DUNCAN, J.S., GROVE- WHITE, D.H., 484 MURRAY, R. D. & EVANS, N.J. (2015) The high association of bovine 485 digital dermatitis *Treponema* spp. with contagious ovine digital dermatitis 486 the presence of *Fusobacterium necrophorum* 487 lesions and and Dichelobacter nodosus. Journal of Clinical Microbiology 53, 1628-1638 488

489

TAN, Z. L., NAGARAJA, T. G., & CHENGAPPA, M. M. (1996) *Fusobacterium necrophorum* infections: virulence factors, pathogenic mechanism, and
control measures. *Veterinary Research Communications* 20, 113-140

493

THOMAS, J. H. (1962) Bacteriology and histopathology of footrot in sheep. *Australian Journal of Agricultural Research* 13, 725

496

4	
4	
5	
6	
7	
1	
8	
۵	
3	
10	
11	
12	
12	
13	
14	
15	
15	
16	
17	
10	
10	
9 10 11 12 13 14 15 16 17 18 19	
20	
24	
21	
22	
23	
24	
20 21 22 23 24 25 26 27 28 29 30 31 22 33 4 35 36 37 38 940 41	
25	
26	
20	
27	
28	
20	
23	
30	
31	
22	
32	
33	
34	
25	
30	
36	
37	
20	
38	
39	
40	
11	
41	
42	
43	
44	
45	
46	
47	
48	
49	
49 50	
50	
51	
52	
53	
54	
55	
56	
57	
58	
59	
60	

WASSINK, G. J., MOORE, L. J., GROGONO-THOMAS, R. & GREEN, L. E. 497 (2005) Footrot and interdigital dermatitis in sheep: farmers' practices, 498 opinions and attitudes. Veterinary Record **157**, 761-765 499

500

WITCOMB, L. A., GREEN, L. E., CALVO-BADO, L. A., RUSSELL, C. L., 501 SMITH, E. M., GROGONO-THOMAS, R. & WELLINGTON, E. M. (2015) 502 First study of pathogen load and localisation of ovine footrot using 503 fluorescence in situ hybridisation (FISH). Veterinary Microbiology **176**, 504 321-327 505

506

WITCOMB, L. A., GREEN, L. E., KALER, J., UL-HASSAN, A., CALVO-BADO, 507 L. A., MEDLEY, G. F., GROGONO-THOMAS, R. & WELLINGTON, E. M. 508 (2014) A longitudinal study of the role of Dichelobacter nodosus and 509 510 Fusobacterium necrophorum load in initiation and severity of footrot in sheep. Preventive Veterinary Medicine 115, 48-55 511

512

513

515 Figure legends

FIG 1: Bacterial prevalence in the ovine interdigital skin from healthy, interdigital dermatitis and footrot feet biopsies. Prevalence and confidence intervals (CI 95%) are shown for total *Dichelobacter nodosus* (a); virulent and benign *D. nodosus* (b); *Fusobacterium necrophorum* (c); *Treponema* spp. (d). Mild ID (interdigital dermatitis score 1); m/s ID (moderate to severe ID scores 2, 3 and 4). Data were analysed by Fisher's Exact Test. *P ≤ 0.05 , **P ≤ 0.01 , ***P ≤ 0.001 , ****P ≤ 0.0001

FIG 2: Bacterial load in the ovine interdigital skin from healthy, interdigital dermatitis and footrot feet biopsies. Load of total Dichelobacter nodosus (a), virulent *D. nodosus* (b), *F. necrophorum* (c) and *Treponema* spp. (d) as percentage of total eubacterial DNA. Due to very low numbers of positive samples, mild ID and ms ID have been pooled together as ID (interdigital dermatitis) for *F. necrophorum* (c), and for *Treponema* spp. (d). Healthy = 79 samples; mild ID = 39 samples; m/s ID = 26 samples; footrot = 97 samples. Mean is indicated by a black horizontal line. Data were analysed by Dunn's multiple comparisons test. *P ≤ 0.05 , **P ≤ 0.01 , ***P ≤ 0.001 , ****P ≤ 0.0001 . Number 0.001 (y axis): results below of the detection limit. mild ID score 1; ms ID: moderate to severe ID scores 2, 3 and 4.

537 TABLE 1: Number of visits to the abattoir and number of biopsies collected

538 from healthy, interdigital dermatitis and footrot ovine feet.

	Date of visit to abattoir	N° of healthy feet	N° of ID feet	N° of footrot feet	N° of sheep with all four feet sampled	Total n° of samples collected
	21/10/2013 1,2	32	6	2	10	40
	01/11/2013*1,2	0	20	20	0	40
	04/11/2013*1,2	4	4	30	0	38
	13/12/2013 ^{1,2}	14	7	19	10	40
	16/12/2013 ^{1,2}	10	19	10	10	39
	19/01/2015 ^{1,3}	19	9	16	10	44
	Total	79	65	97	40	241
540	ID= interdigital dermatitis					
541	*It was not possible to follow the same animal in the processing line					
542	¹⁻³ Scorer 1 (GM),	, scorer 2 (MB), score	er 3 (MA)		
543						
544						

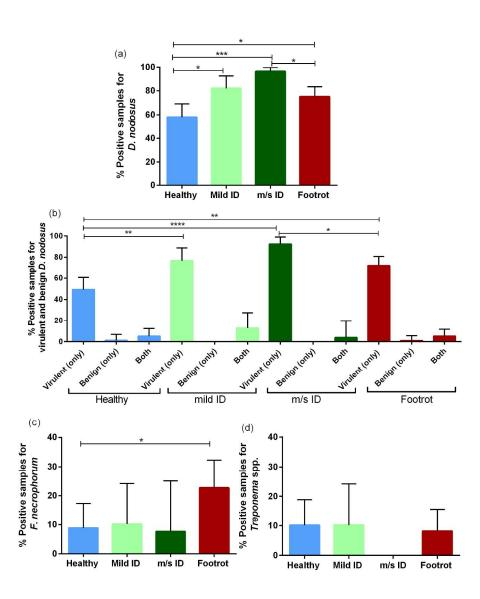

FIG 1 Maboni et al

FIG 1: Bacterial prevalence in the ovine interdigital skin from healthy, interdigital dermatitis and footrot feet biopsies. Prevalence and confidence intervals (CI 95%) are shown for total Dichelobacter nodosus (a); virulent and benign D. nodosus (b); Fusobacterium necrophorum (c); Treponema spp. (d). Mild ID (interdigital dermatitis score 1); m/s ID (moderate to severe ID scores 2, 3 and 4). Data were analysed by Fisher's Exact Test. *P ≤0.05, **P ≤0.01, ***P ≤0.001, ****P ≤0.001 220x268mm (300 x 300 DPI)

Footrot

Footrot

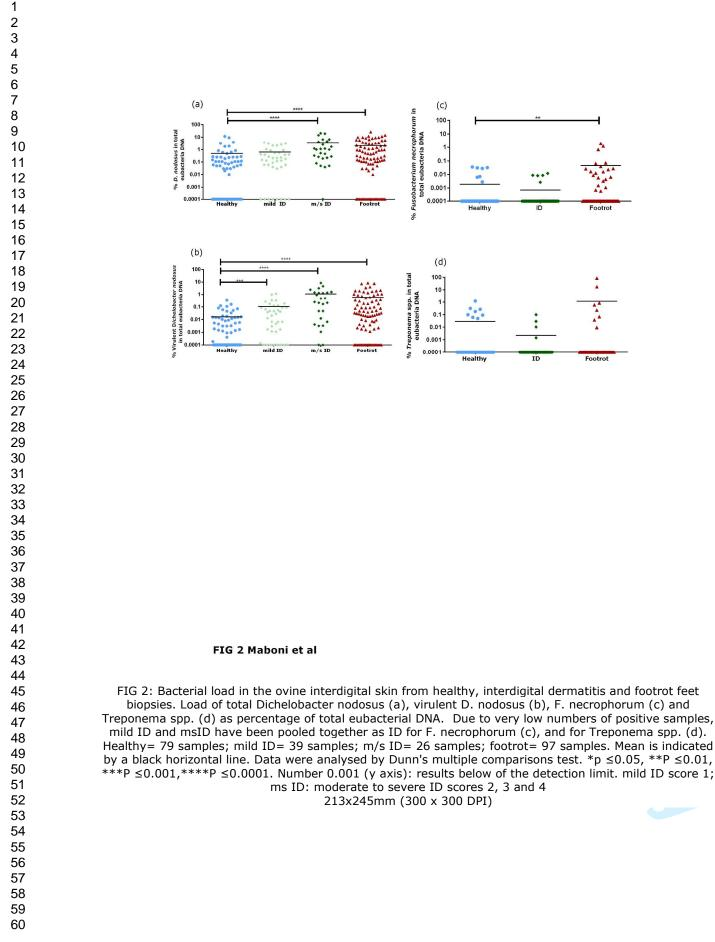

https://mc.manuscriptcentral.com/vetrec



